# **Back-breaking Work: Thoracolumbar Injury Classification and Severity score**

### LEARNING OBJECTIVES

- . Be familiar with the Thoracolumbar Injury Classification and Severity (TLICS) score.
- 2. Understand how to apply the TLICS scoring system to traumatic spine injury cases in your practice.

### **INTRODUCTION** (2)

**TLICS** is a scoring and classification system developed by the Spine Trauma Study Group in response to limited prognostic value of other classification systems, which also generally do not suggest treatment pathways.

The **TLICS** score is based on **three** components:

- 1. Injury morphology
- 2. Posterior ligamentous complex (PLC) integrity
- **3. Neurologic status** of the patient

A numerical score is calculated for each category, with a lower point value assigned to a less severe or less urgent injury and a higher point value assigned to a more severe injury requiring urgent management. Each injured level is scored separately and the highest score becomes the total TLICS score. The total score helps guide decision making about surgical versus nonsurgical management.

Familiarity with the TLICS will help radiologists who interpret spine trauma imaging studies to effectively communicate findings to spine trauma surgeons.

(1) The TLICS with Its Subcategories and Scoring		Table 2(2)TLICS Treatment Guidelines for Spine Injury		
	Di	TLICS Score Treatment Recommendation		
Injury Category	Point Value	0-3Nonsurgical4Nonsurgical or surgical		
Injury morphology		≥5 Surgical		
Compression	1			
Burst	2	Score of <b>3 or lower</b> generally indicates <b>nonsurgical</b> approach with brace immobilization and		
Translation or rotation	3			
Distraction	4			
PLC status		active patient mobilization.		
Intact	0	Score of <b>5 or higher</b> warrants		
Injury suspected or indeterminate	2	surgical intervention with deformity correction, neurologic		
Injured	3			
Neurologic status		decompression if necessary, and		
Intact	0	stabilization.		
Nerve root involvement	2			
Spinal cord or conus medullaris injury		Score of 4 indicates an		
Incomplete	3	intermediate zone where surgical		
Complete	2	or nonsurgical treatment may be		
Cauda equina syndrome	3	equally appropriate. (3)		



ntact



# MICHAEL CARUSO DO, HAO LO MD EMERGENCY RADIOLOGY, UMASS MEMORIAL MEDICAL CENTER, WORCESTER, MA

# **INJURY MORPHOLOGY**

1. Compression 2. Translation/rotation 3. Distraction

Compression 1 pnt	Burst 2 pnts	
Simple compression Wedge deformity	<ul> <li>Compression with retro- pulsion of superoposterior</li> </ul>	
	body fragment	
ranslation/rotation 3 pnts	Distraction 4 pnts	
ranslation/rotation 3 pnts	Distraction 4 pnts	
Rotatory / shearing	<ul> <li>Horizontal fracture of</li> </ul>	

elements

## **PLC INTEGRITY**

ntegrity of Posterior Ligamentous Complex

Suspected injury

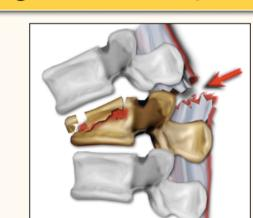

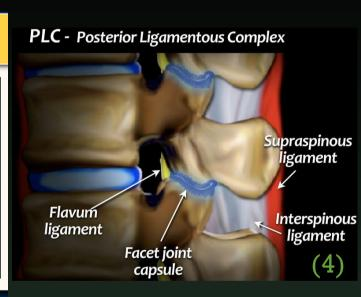

Figure 3. Computer-gener-ated 3D models illustrate the

construction crane. Latera views of the spine (a) and a

construction crane (b) show

in anteriorly displaced cent

n the spinal vertebrae similar

arm. The resulting baseline flex-

on force (solid arrow) on the

LC is similar to the tension

e crane's lifting cable.

the force on the crane lifting

of gravity that creates a con essive force (dotted arrow)

similar mechanical structure ne thoracolumbar spine and

#### **NEUROLOGIC STATUS** Neurological status

Neur orogical status		
- Intact	0	
- Nerve root	2	
<ul> <li>Complete cord</li> </ul>	2	
<ul> <li>Incomplete cord</li> </ul>	3	
- Cauda equina	3	(4)

- Myelopathy or nerve compression
- Retropulsion of a body fragment and the percentage of **narrowing** of the spinal canal
- Epidural hematoma

The **neurologic status** is described by clinicians in increasing order of urgency as (1):

- Neurologically intact
- Nerve **root** injury
- Complete (motor and sensory) spinal cord
- Incomplete (motor or sensory) spinal cord or cauda equina injury

**1. Compression** descriptor is assigned when the vertebral body fails under axial loading Less severe form = simple compression fracture

- with buckling of the anterior wall of the vertebrae and accentuated kyphosis
- the vertebral body between the pedicles with various degrees of retropulsion (burst fracture)

 Rotation/Translation forces are primarily responsible for spinal column failure. More destruction of normal anatomy and more instability than compression. Note: "Translation" = "Dislocation" Findings:

- AP film: horizontal separation of the spinous processes or acutely altered alignment of the pedicles above and below the level of the injury
- Axial CT: shift in the midline sagittal plane across the injury site
- Sagittal CT: provide detail to look for a facet jump or fracture

. Distraction morphology is surmised when one part of the spinal column is separated from the other leaving a space in between.

### **CT features** of PLC pathology are:

- Widening of the interspinous space
- Avulsion fractures or transverse fractures of spinous processes or articular facets
- Widening or dislocation of facet joints
- Vertebral body translation or rotation

### **MRI features** of PLC pathology are: **Definite**: 3 points

 Loss of normal low signal intensity of the ligamenta flava or supraspinous ligaments on T1 and T<sub>2</sub>

#### Indeterminate: 2 points

- Edema without clear rupture; high signal intensity of the interspinous ligaments or along the facet joints on T<sub>2</sub> SPIR or STIR
- The radiologist should report the following (4):

form = failure of posterior cortex of

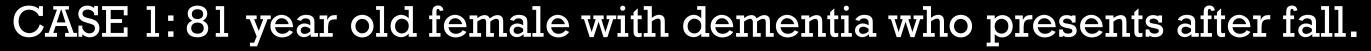

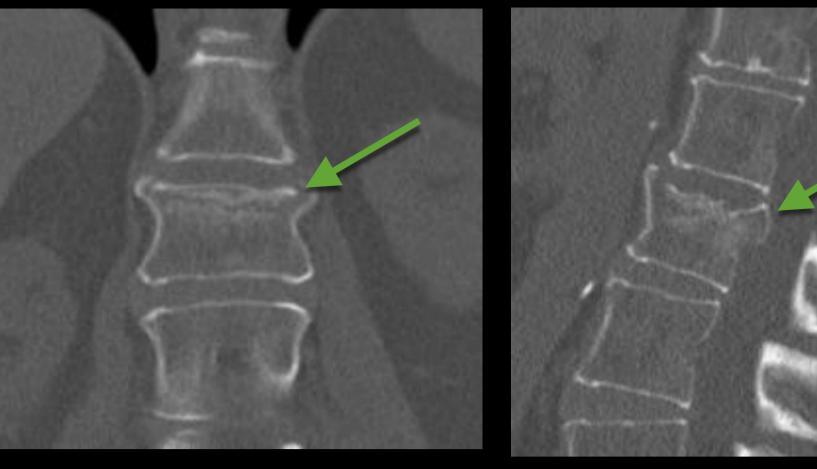



CASE 2:61 year old male restrained driver hit a parked truck at 80 miles per hour.

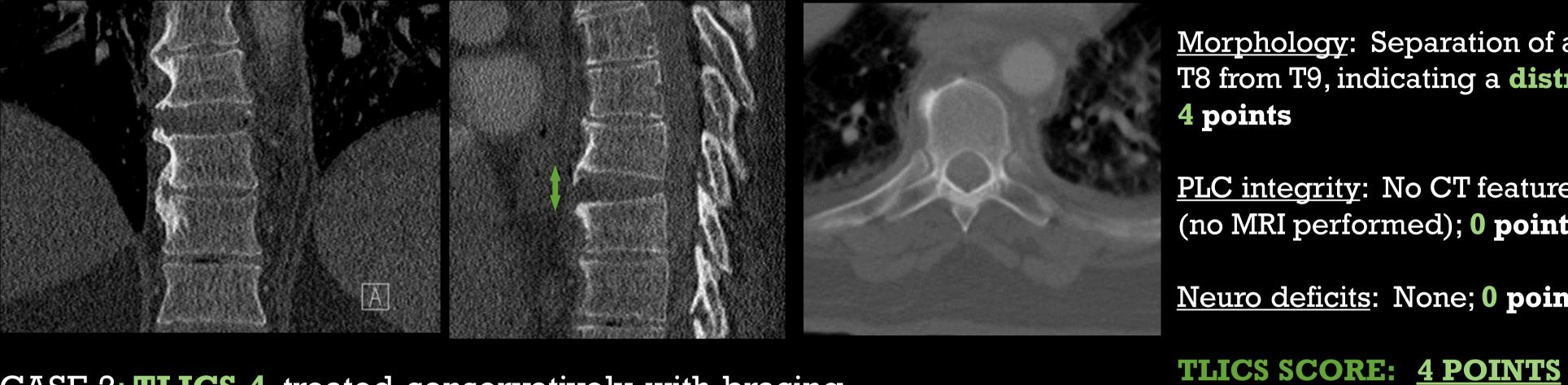

CASE 2: TLICS 4, treated conservatively with bracing

CASE 3: 20 year old male fell 25 to 40 feet from a tree.

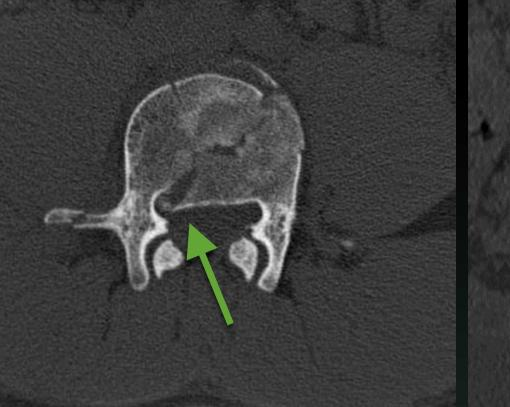

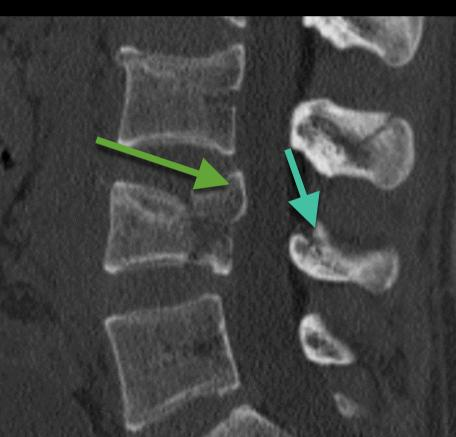

CASE 3: **TLICS 5** (or 7), treated surgically with posterior fusion.

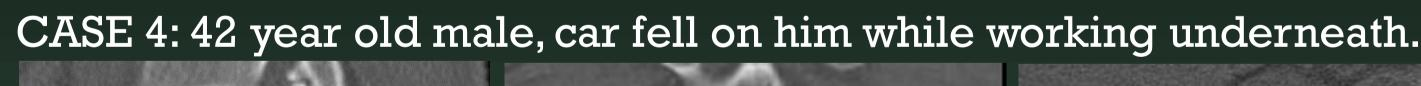

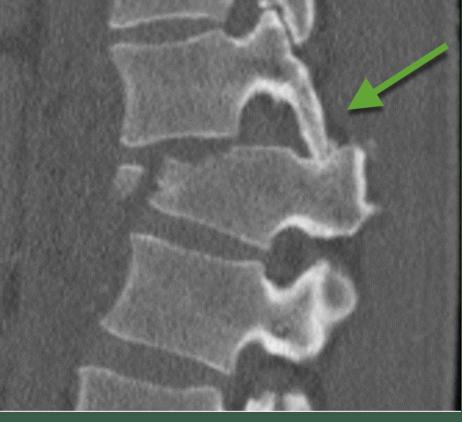

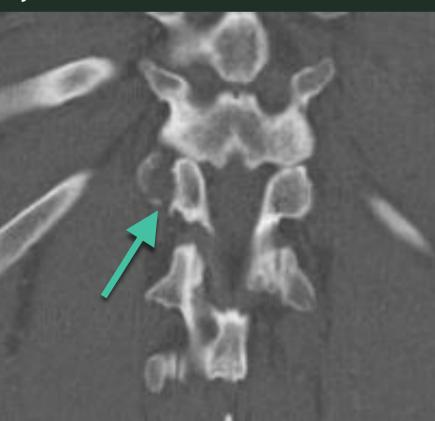

CASE 4: **TLICS** 9, treated surgically with posterior fusion.

**CONCLUSION:** The TLICS is designed to depict the features important in predicting spinal stability, future deformity, and progressive neurologic compromise, and thereby facilitate appropriate treatment recommendations. In operative candidates, features of this classification system, such as posterior ligamentous complex (PLC) integrity and the neurologic status of the patient, serve to direct the optimal surgical approach.

- 2005;30(20):2325-2333
- Bharti Khurana, MD, et al. Traumatic Thoracolumbar Spine Injuries: What the Spine Surgeon Wants to Know. RadioGraphics 2013; 33:2031–2046.
- Radiology Assistant: http://www.radiologyassistant.nl/en/p55d972133b8d7/spine-injury-tlics-classification.htm





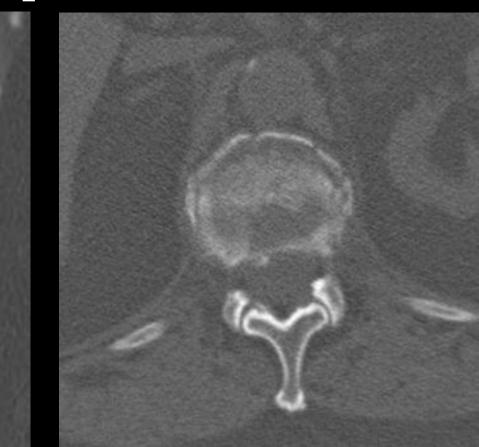

<u>Morphology</u>: T9 compression fracture with **retropulsion** of superoposterior body fragment (burst fracture); **2 points** 

<u>PLC integrity</u>: No CT features of PLC pathology (no MRI performed); **0** points

<u>Neuro deficits</u>: None; **0 points** 

TLICS SCORE: <u>2 POINTS</u>

<u>Morphology</u>: Separation of anterior elements of T8 from T9, indicating a **distraction** injury of T8; 4 points

<u>PLC integrity</u>: No CT features of PLC pathology (no MRI performed); **0 points** 

<u>Neuro deficits</u>: None; **0 points** 

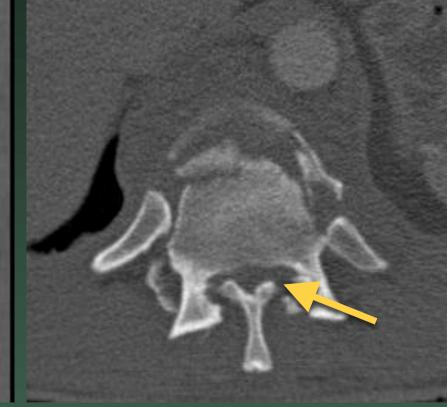

(burst fracture), facet joints intact (Note: it could be argued that the L4 spinous process fracture indicates distraction); 2 points (or 4 points) <u>PLC integrity</u>: CT and MRI features of PLC

Morphology: L4 compression fracture with

retropulsion of superoposterior body fragment

pathology, including spinous process fractures and high T2 signal intensity of interspinous ligaments; 3 points

<u>Neuro deficits</u>: None; **0 points** 

**TLICS SCORE:** <u>5 POINTS</u> (or 7 points)

### <u>Morphology</u>:

Translation via bilateral "jumped" facets of T11 on T12 (it can be argued that distraction is not the main feature of the fracture); **3 points** 

<u>PLC integrity</u>: Fracture of the T12 right articular facet, facet dislocation (as above), and almost 100% narrowing of spinal canal; **3 points** 

<u>Neuro deficits</u>: Complete cord; **3 points** 

TLICS SCORE: <u>9 POINTS</u>

#### REFERENCES

Vaccaro AR, et al. A new classification of thoracolumbar injuries: the importance of injury morphology, the integrity of the posterior ligamentous complex, and neurologic status. Spine

Rihn JA, et al. A review of the TLICS system: a novel, user-friendly thoracolumbar trauma classification system. Acta Orthop 2008;79(4):461–466.